

Myelodysplastic syndrome versus idiopathic cytopenia of undetermined significance: the role of morphology in distinguishing between these entities

Talyta Ellen de Jesus dos Santos
Romélia Pinheiro Gonçalves
Fernando Barroso Duarte

Universidade Federal do Ceará – UFC,
Fortaleza, CE, Brazil

Myelodysplastic syndrome (MDS) is a heterogeneous group of diseases characterized by ineffective and dysplastic hematopoiesis and pancytopenia in the peripheral blood⁽¹⁾. Minimal diagnostic criteria for MDS have been discussed by several working groups. The term idiopathic cytopenia of undetermined significance (ICUS) has been proposed to define patients who do not fill minimal criteria for MDS but present with persistent cytopenia not attributable to a hematological or non-hematological disease⁽²⁾. In medical services where immunohistochemistry, cytogenetics and studies of progenitor cell assays are still not available, the morphologic parameters may be the center of the diagnosis of ICUS. Several working groups have also discussed minimal morphological criteria for 'bone marrow dysplasia'. Based on these discussions, at least 10% of all cells in a given lineage should produce signs of dysplasia to fill this important criterion⁽³⁾. Patients with ICUS present mild dysplasia in one or more hematopoietic lineages. Figures 1 & 2 illustrate the myelogram of one patient with ICUS and one patient with MDS showing the levels of dysplasia in both settings. Distinguishing between these entities is important to understand the similarities and differences in pathologic mechanisms of the two hematologic diseases and so to direct the correct management of patients.

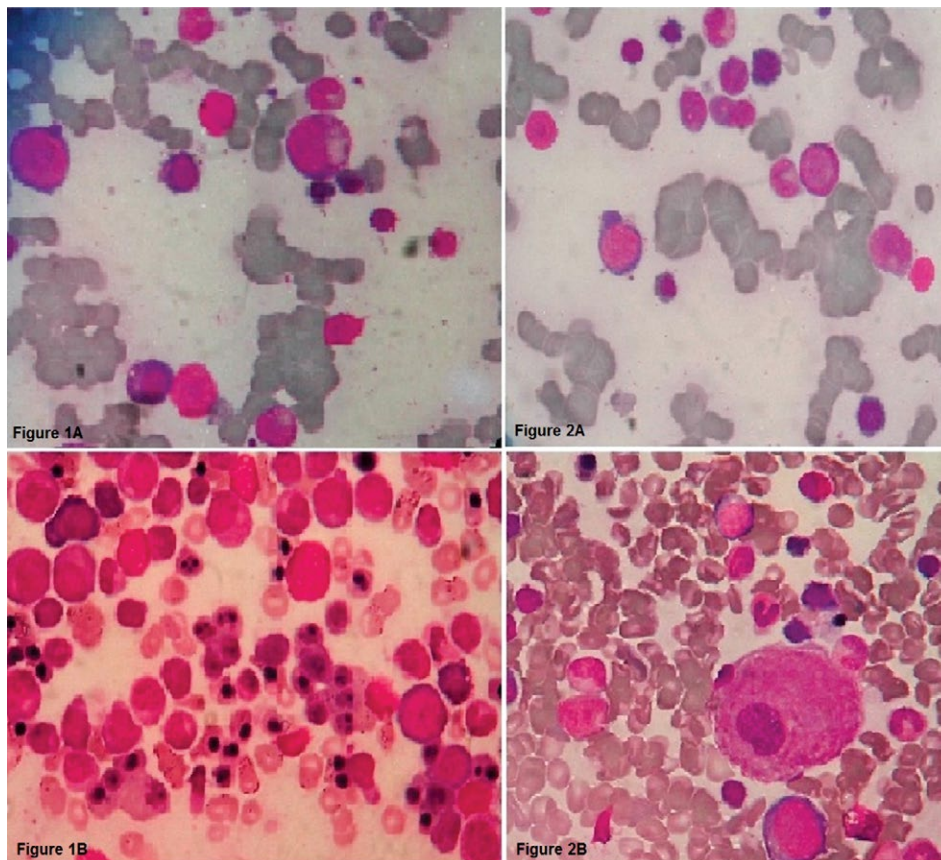

Figure 1A and 1B – Mild dyserythropoiesis (<10%) in patient with ICUS; presence of blasts
Figure 2A – Dyserythropoiesis (>10%)
Figure 2B – Dysmegakaryopoiesis; presence of blasts in patient with MDS (magnification: 1000x; HE stain)

Conflict-of-interest Disclosure:
The authors declare no competing financial interest

Submitted: 5/19/2013
Accepted: 6/5/2013

Corresponding author:
Talyta Ellen de Jesus dos Santos
Universidade Federal do Ceará
Departamento de Análises Clínicas e
Toxicológicas
Rua Capitão Francisco Pedro, 1210 -
Rodolfo Teófilo
60430-370 Fortaleza, CE, Brazil
talytaellen08@hotmail.com

www.rbhh.org or www.scielo.br/rbhh

DOI: 10.5581/1516-8484.20130069

References

1. Schroeder T, Ruf L, Bernhardt A, Hildebrandt B, Aivado M, Aul C, et al. Distinguishing myelodysplastic syndromes (MDS) from idiopathic cytopenia of undetermined significance (ICUS): HUMARA unravels clonality in a subgroup of patients. *Ann Oncol.* 2010;21(11):2267-71.
2. Valent P, Bain BJ, Bennett JM, Wimala F, Sperr WR, Mufti G, et al. Idiopathic cytopenia of undetermined significance (ICUS) and idiopathic dysplasia of uncertain significance (IDUS), and their distinction from low risk MDS. *Leuk Res.* 2012;36(1):1-5.
3. Valent P, Horny HP, Bennett JM, Fonatsch C, Germing U, Greenberg P, et al. Definitions and standards in the diagnosis and treatment of the myelodysplastic syndromes: Consensus statements and report from a working conference. *Leuk Res.* 2007;31(6):727-36.