JAGS AUGUST 2015–VOL. 63, NO. 8 LETTERS TO THE EDITOR

### **ACKNOWLEDGMENTS**

Presented at the 10th International Congress of the European Union Geriatric Medicine Society as a poster presentation, Rotterdam, the Netherlands, September 18, 2014.

Conflict of Interest: None.

Author Contributions: Lim, Alami, Goh, Zhang, Png: study design, acquisition of participants and data, data analysis and interpretation, manuscript preparation.

Sponsor's Role: There was no sponsor for this study.

### REFERENCES

- Fine A, Patterson J. Severe hyperphosphatemia following phosphate administration for bowel preparation in patients with renal failure: Two cases and a review of the literature. Am J Kidney Dis 1997;29:103–105.
- Fass R, Do S, Hixson L. Fatal hyperphosphatemia following Fleet Phospo-Soda in a patient with colonic ileus. Am J Gastroenterol 1993;88:929–932.
- Caswell M, Thompson WO, Kanapka JA et al. The time course and effect on serum electrolytes of oral sodium phosphates solution in healthy male and female volunteers. Can J Clin Pharmacol 2007;14:e260–e274.
- Ori Y, Rozen-Zvi B, Chagnac A et al. Fatalities and severe metabolic disorders associated with the use of sodium phosphate enemas. Arch Intern Med 2012;172:263–265.
- Mendoza J, Legido J, Rubio S et al. Systematic review: The adverse effects of sodium phosphate enema. Aliment Pharmacol Ther 2007;26:9–20.

# CASE REPORTS

# ASYMPTOMATIC FLOOR-OF-MOUTH MASS IN A 79-YEAR-OLD WOMAN MISINTERPRETED AS A SUBLINGUAL GLAND MUCOUS EXTRAVASATION CYST

To the Editor: A 79-year-old woman presented to the Clinic of Stomatology, Federal University of Ceará (Sobral, Brazil) with referral to evaluate a firm intraoral growth previously interpreted as an oral ranula (sublingual gland mucous extravasation cyst). Initially during the anamnesis, the woman did not remember any dental or medical procedures that she believed to be related to the appearance of the lesion, and she denied smoking, alcohol abuse, any drug consumption, or a history of oral trauma. Intraoral examination detected a firm swelling on the left floor of the mouth of normal color. The mass had not been progressively increasing in size and was not affecting her ability to swallow, speak, chew, or breathe. X-ray showed no abnormalities, and no sialolith was evident. After the initial consultation, an excisional biopsy was performed under local anesthesia, and the surgical specimen was sent for histopathological analysis.

Low-power microscopic examination showed a multilocular cystic lesion coated with epithelium that sometimes had papillary projections toward the cystic lumen and salivary glandular remains on the periphery of the specimen. The epithelial lining of the cysts was composed of columnar and cuboid cells in one or two layers and was sometimes coated with oncocytic cells. The cystic spaces were partially filled with amorphous and eosinophilic material, where numerous crystalloids or Psammoma bodies were seen. These crystalloids were of various shapes, such as rectangular, polyhedral, and bassinet. They were not birefringent under polarized light and were negative to Masson Trichrome, although they were compatible with crystalloids of the nontyrosine type. According to the clinical and histopathological findings, the final diagnosis was oncocytic papillary cystoadenoma. The lesion had not recurred as of 2-year follow-up (Figure 1).

1705

The oral cavity of elderly adults is prone to a wide number of oral pathologies, varying from nonneoplastic conditions to benign and malignant diseases. 1 A rare case of oncocytic papillary cystoadenoma with crystalloids of the nontyrosine type in a elderly woman with an atypical presentation is presented. This case has educational importance because of the vast spectrum of differential diagnoses. Elderly adults with floor mouth lesions should be examined for ranula, dermoid cyst, abscess, lipoma, lymphoma, and salivary gland tumors as potential diagnoses.<sup>2</sup> Ranula are lesions that characteristically derive from the sublingual glands and dissect from the floor of mouth through the mylohyoid muscle into the lateral neck.<sup>2</sup> Ranula present as firm and asymptomatic masses (as in this case) and usually have a history of progressively increasing in size (unlike this case), which can lead to severe functional impairments in elderly persons.<sup>3</sup> Clinicians should consider a malignant process when a soft tissue mass is present in the sublingual region. Minor polymorphous gland low-grade salivary adenocarcinoma can have a presentation similar to that of the present case. A polymorphous low-grade adenocarcinoma was reported in an 81year-old individual with a slow-growing asymptomatic floor mouth mass resembling the present clinical picture.4 Histopathological evaluation was essential to reach the final diagnosis. Cystadenoma is a rare, benign salivary gland neoplasia, with a slight predominance in middleaged women.<sup>5</sup> Histologically, this lesion may present as unicystic or multicystic and circumscribed or encapsulated, and it can be classified as papillary or mucinous, with the papillary pattern being the most common type. 5 The cystic epithelial coating shows varied cell differentiation, including oncocytes, mucous cells, signet ring cells, apocrine glands, and stratified squamous epithelium.<sup>5</sup> Intraluminal crystalloids are rarely observed.<sup>6</sup> Thus, to the knowledge of the authors of the current study, this is the first description of an oncocytic papillary cystadenoma with non-tyrosine-related-type crystalloids in the geriatric literature. Case reports of papillary cystadenoma treated using simple excision did not have evident recurrence, 5,6 as observed in this case. Recurrence of the lesion can be associated with incomplete excision and clinical misdiagnosis.<sup>5</sup> Thus, correct diagnosis and long-term follow-up of the individual are strongly recommended.

In brief, this case highlights the importance of meticulous inspection of the oral cavity in elderly adults. Regardless of the rarity of oncocytic papillary cystadenoma with non-tyrosine-related-type crystalloids, floor mouth lesions in elderly adults constitute a challenge.

Karuza Maria Alves Pereira, DDS, PhD Division of Oral Pathology, School of Dentistry, Federal University of Ceará—Sobral Campus, Sobral, Brazil 1706 LETTERS TO THE EDITOR AUGUST 2015-VOL. 63, NO. 8 JAGS

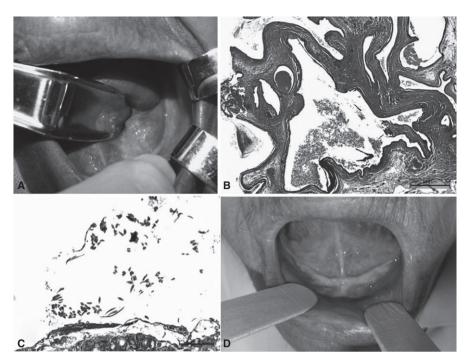

Figure 1. (A) Intraoral examination showing swelling of the left floor of the mouth. (B) Histological sections showing multilocular cystic lesion lined by epithelium with papillary projections and columnar, cuboid, and oncocytic cells in one or two layers (hematoxylin-eosin stain, x100). (C) The cystic spaces were partially filled with amorphous and eosinophilic material, where numerous non-tyrosine crystalloids were observed (hematoxylin-eosin stain, x400). (D) Clinical presentation after 2 years of follow-up showing a normal appearance.

Thâmara Manoela Marinho Bezerra, DDS Postgraduate Program in Dentistry, Federal University of Ceará, Fortaleza, Brazil

Filipe Nobre Chaves, DDS, MSc Division of Stomatology, School of Dentistry, Federal University of Ceará—Sobral Campus, Sobral, Brazil

Francisco Samuel Rodrigues Carvalho, DDS Department of Oral and Maxillofacial Surgery, Walter Cantídeo Universitary Hospital, Federal University of Ceará, Fortaleza, Brazil

Sthefane Gomes Feitosa, DDS School of Dentistry, Federal University of Ceará—Sobral Campus, Sobral, Brazil

Assis Filipe Medeiros Albuquerque, DDS Postgraduate Program in Dentistry, Federal University of Ceará, Fortaleza, Brazil

Ana Paula Negreiros Nunes Alves, DDS, PhD Division of Oral Pathology, Federal University of Ceará, Fortaleza, Brazil

Fábio Wildson Gurgel Costa, DDS, PhD Division of Oral Radiology, School of Dentistry, Federal University of Ceará, Fortaleza, Brazil

#### **ACKNOWLEDGMENTS**

Conflict of Interest: The editor in chief has reviewed the conflict of interest checklist provided by the authors and

has determined that the authors have no financial or any other kind of personal conflicts with this paper.

Author Contributions: Pereira, Bezerra, Costa: preparation of draft. Chaves, Carvalho, Feitosa: data collection. Albuquerque, Alves: completion of manuscript.

Sponsor's Role: None.

# **REFERENCES**

- Atashrazm P, Sadri D. Prevalence of oral mucosal lesions in a group of Iranian dependent elderly complete denture wearers. J Contemp Dent Pract 2013;14:174–178.
- Fernando HR, Pollan LD, Zhou Z. Floor of mouth mass. Oral Surg Oral Med Oral Pathol Oral Radiol 2013;116:270–274.
- Saji N, Aoki J, Shibazaki K et al. A case of impaired tongue movement in an elderly person. Diagnosis: Sublingual ranula. Eur Neurol 2013;70:329–330.
- Blanchaert RH, Ord RA, Kumar D. Polymorphous low-grade adenocarcinoma of the sublingual gland. Int J Oral Maxillofac Surg 1998;27:115–117.
- Lim CS, Ngu I, Collins AP et al. Papillary cystadenoma of a minor salivary gland: Report of a case involving cytological analysis and review of the literature. Oral Surg Oral Med Oral Pathol Oral Radiol Endod 2008;105:e28– a23
- Bezić J, Glavina-Durdov M. Salivary oncocytic cystadenoma with intraluminal crystalloids: A case report with review of the literature. Head Neck Pathol 2011;5:419–422.

# FAILURE OF GLUCOSE MONITORING IN AN INDIVIDUAL WITH PSEUDOHYPOGLYCEMIA

To the Editor: In June 2013, a 65-year-old African-American woman with a history of embolic stroke and non-insulin-dependent diabetes mellitus presented to the hospital with a chief complaint of new acute right facial numbness, facial droop, and right upper extremity weakness. She was